

Erratum

Erratum to : ‘Recommendations of the EVA GEC ESTRO Working Group: prescribing, recording, and reporting in endovascular brachytherapy. Quality assurance, equipment, personnel and education’ [Radiother. Oncol. 59 (2001) 339-360][☆]

Richard Pötter^{a,*}, Erik Van Limbergen^b, Wim Dries^c, Youri Popowski^d, Veronique Coen^e, Claudia Fellner^a, Dietmar Georg^a, Christian Kirisits^a, Peter Levendag^e, Hans Marijnissen^e, Ugo Marsiglia^f, Jean-Jaques Mazon^g, Boris Pokrajac^a, Pierre Scalliet^h, Vittorio Tamburini^f

^aDepartment of Radiotherapy and Radiobiology, University of Vienna, Austria

^bDepartment of Radiation Oncology, Universitair Ziekenhuis Gasthuisberg, Leuven, Belgium

^cDepartment of Radiotherapy, Catharina Ziekenhuis Eindhoven, The Netherlands

^dDivision of Radiation Oncology, Hôpital Cantonal Université Geneve, Switzerland

^eDepartment of Radiation Oncology, Daniel Den Hoed Kliniek Rotterdam, The Netherlands

^fDivisione di Radioterapia, European Institute of Oncology, Milano, Italy

^gService de Radiothérapie, Hôpital Pitié Salpêtrière, Paris, France

^hService de Radiothérapie Oncologique, Université Catholique de Louvain, Bruxelles, Belgium

The Publisher regrets that Fig. 6 was incorrectly reproduced in the above article.
The corrected figure is reprinted overleaf.

[☆] PII of original article: S0167-8140(00)00335-2

* Corresponding author.

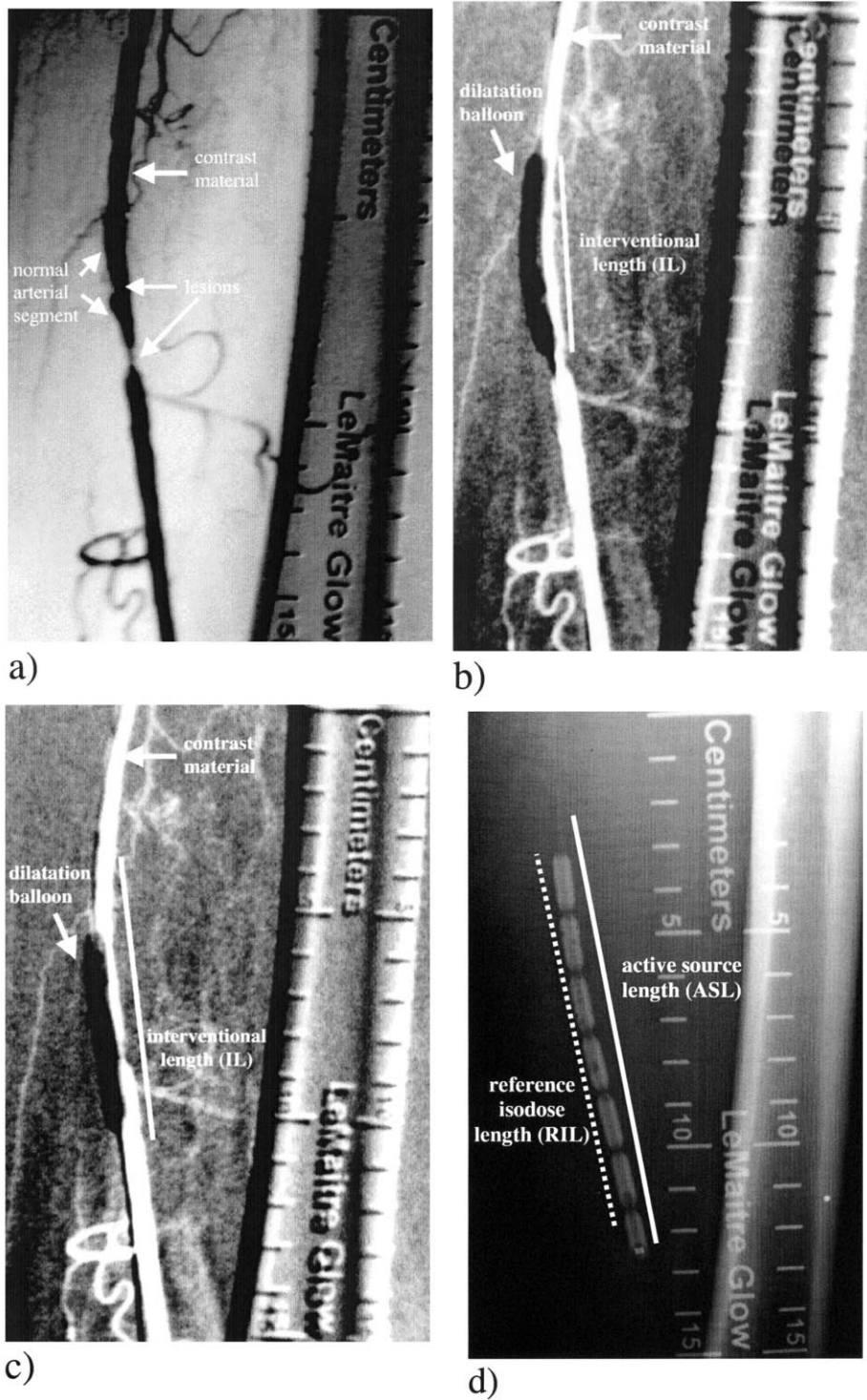

Fig. 6. (a) Digital subtraction angiography (DSA) of stenotic (>50% luminal reduction) lesions of left femoro-popliteal artery with normal segment in between. (b) DSA of proximal PTA balloon position (4 cm length/5 mm diameter) indicating a 45 mm IL. (c) DSA of distal PTA balloon position (4 cm length/5 mm diameter). The second balloon position is overlapping the proximal PTA position expanding the IL to 75 mm. (d) X-ray verification of 7F PARIS delivery catheter showing the 105 mm ASL resulting in a 100 mm RIL. Provided in co-operation with Prof Erich Minar, Division of Angiology, Department of Internal Medicine II, University Hospital Vienna, Austria.